# Factors Affecting the Outcome in the Correction of Angular **Deformities around the Knee Using Extraperiosteal Tension Band Plate: A Local Experience**

Munzir I. A. Gaboura, Kabiruddine Kazi, AlShahid A. Abak, Mohamed AlRumaih, Adel AlKenani

Department of Reconstructive Orthopaedics, Division of Paediatric Orthopaedic, King Fahad Medical City, Riyadh, Saudi Arabia

#### Abstract

Objectives: The aim of this study is to reflect on our local experience with extraperiosteal tension band plate around the knee and the factors that affect the outcome. Methods: This is a retrospective review of 21 patients (34 limbs) and involving 35 segments gathered and treated during a period from 2007 to 2018 by a single surgeon employing a standardized technique. The inclusion criteria were all patients with coronal plane deformities around the knee with an open physis, regardless of pathological background. Patients who had previous or concurrent surgeries for the same problem were excluded from the study. Patients' age and body mass index were recorded. Mechanical axis deviation (MAD) distance, tibio-femoral (T-F) angle, mechanical lateral distal femoral angle, and mechanical medial proximal tibia angle were measured from a standing anteroposterior radiograph. Results: The average age was 6.5 years, and the mean duration of treatment was 13.6 months, with "sick physis" requiring longer durations. The mean rate of correction of T-F angle was 1.5°/month. The MAD distance improved at an average rate of 2.4 mm/month. The distal femur physis improved at a rate of 0.69°/month, while the proximal tibia physis improved at a rate of 0.58°/ month. Conclusion: The severity of preoperative deformity influenced the rate of correction, and this is further influenced by the pathological background and physis treated, femora faster than tibiae. Patients with more than 3 years of growth remaining showed faster correction.

Keywords: Angular deformity, guided growth, hemiepiphysiodesis, mechanical axis, tension band plate

### INTRODUCTION

Hemiepiphysiodesis in treating knee deformities in children has evolved over the years. Available options are either open or percutaneous and either temporary or permanent with various techniques and implants.[1-4]

Hemiepiphyseal stapling technique by Blount and Clarke<sup>[5,6]</sup> and percutaneous transphyseal screw technique by Métaizeau et al.<sup>[7,8]</sup> have all been in wide practice. Concerns such as metal back-out and premature physeal arrest in addition to inadvertent overcorrection and under-correction led to wean off from Blount and Clarke technique over the past two decades. The downside of Métaizeau et al.'s technique could be the postulated compression effect on the physis providing a slow correction.

The tension band plate (TBP) concept since the advent by Stevens<sup>[9]</sup> has been a standard approach by most surgeons.<sup>[10-12]</sup> The ease of application and the excellent results to date have led to the widespread use. The TBP applied at the periphery

Acc	Access this article online			
Quick Response Code:	Website: www.journalmsr.com			
	<b>DOI:</b> 10.4103/jmsr.jmsr_42_20			

of the growth plate acts as a hinge allowing divergence of screws as the growth progress, and as the bending moment increases, the plate itself bends, preventing compression and hence decreasing the risk of local growth plate tethering. Many researchers concluded that the concept of osteotomy as a first resort and criterion standard has become outdated.<sup>[9,11,12]</sup>

This study aims to assess the efficacy of the TBP and the parameters that influence the outcome in angular deformity correction.

Address for correspondence: Dr. Munzir I. A. Gaboura, Department of Reconstructive Orthopaedics, Division of Paediatric Orthopaedic, King Fahad Medical City, PO Box: 59046, Riyadh 11525, Saudi Arabia. E-mail: munzirgaboura@gmail.com
<b>Received:</b> 26-04-2020 <b>Revised:</b> 22-05-2020

Published Online: 07-07-2020

This is an open access journal, and articles are distributed under the terms of the Creative Commons Attribution-NonCommercial-ShareAlike 4.0 License, which allows others to remix, tweak, and build upon the work non-commercially, as long as appropriate credit is given and the new creations are licensed under the identical terms.

For reprints contact: reprints@medknow.com

Accepted: 04-06-2020

How to cite this article: Gaboura MI, Kazi K, Abak AA, AlRumaih M, AlKenani A. Factors affecting the outcome in the correction of angular deformities around the knee using extraperiosteal tension band plate: A local experience. J Musculoskelet Surg Res 2020;4:146-51.

Quick

## **MATERIALS AND METHODS**

With prior institutional review board approval and in a retrospective manner, a total of 36 patients were found, of which 21 patients (34 limbs) were included in the study. The inclusion criteria were all patients with coronal plane deformities around the knee with an open physis, regardless of pathological background. Patients with previous surgical intervention or concurrent knee procedures were excluded. The patients were gathered and treated from 2007 to 2018 by a single surgeon employing a standardized technique, with an extraperiosteal TBP and two nonlocking screws instead of stapling or transphyseal screws. The age distribution, etiology, and location of the deformities and outcomes are depicted in Table 1.

The preoperative assessment included measurement of limb length and gait assessment specifically for varus thrust, and the clinical assessment of the deformity, including rotational and sagittal plane deformities as well as patella tracking, and ligamentous laxity was noted as well.

Radiographic assessment included a long-standing anteroposterior (AP) radiograph with the patella facing forward was requested for all patients, and lateral views at the knee and patella if deemed necessary. The mechanical axis deviation (MAD) distance, mechanical lateral distal femoral angle (mLDFA), tibio-femoral (T-F) angle, and mechanical medial proximal tibial angle (mMPTA) were recorded for each deformity [Figures 1, 2 and Tables 2-4].<sup>[13]</sup>

Cases with severe apparent deformity were offered surgery, those with mild deformity were offered observation for a period of 6-12 months, and if their deformity progressed, surgery was indicated.

The radiological indication was a mechanical axis lying outside the inner two zones of six-zone division knee (three medial and three lateral) [Figure 3].<sup>[12]</sup>

Hand bone age was deemed necessary for patients approaching maturity to assess the potential for growth. Our age reference for maturity was 14 in females and 16 in males.

The surgical procedure was done as a day case basis through the pediatric daycare unit under general anesthesia. The surgical time ranged from 30 to 60 min.

The desired correction was the restoration of the mechanical axis within the inner two zones of a six-zone division of an AP radiograph of the knee; when this occurs, there will be an improvement in the position of the ground reaction forces [Figure 3].<sup>[13,14]</sup>

## RESULTS

The endpoint for the procedure was to reach a neutral mechanical axis within the inner two zones of a six-zone

Case number	Age at Surgery (years + months)	Sex	Diagnosis	Deformity	Right leg	Left leg	Duration in months	Results
1	8+4	Female	Vitamin D-dependent rickets	Valgus	Femur	Femur	12	Failed
2	12	Female	Posttraumatic	Valgus		Femur	13	Failed
3	6+4	Male	MED	Valgus	Tibia/femur	Femur	12	Resolved
4	7	Male	MED	Valgus	Femur	Femur	24	Resolved
5	10	Female	IGV (hennekomsyndrome)	Valgus	Femur	Femur	12	Resolved
6	8+4	Male	IGV	Valgus	Femur	Femur	17	Resolved
7	9	Male	IGV	Valgus	Femur		14	Resolved
8	5+5	Male	Vitamin D deficiency rickets	Varus	Tibia	Tibia	16	Resolved
9	3 years	Male	Vitamin D resistant rickets	Varus	Tibia	Tibia	12	Failed
10	5+8	Male	Vitamin D deficiency rickets	Varus	Tibia	Tibia	14	Resolved
11	11yrs	Female	Adolescent Tibia Vara	Varus	Tibia	Tibia	14	Failed
12	10 years+9	Female	Adolescent Tibia Vara	Varus	Tibia	Tibia	16	Resolved
13	12+6	Female	Adolescent Tibia Vara	Varus	Tibia	Tibia	12	Failed
14	12	Male	Adolescent Tibia Vara	Varus		Tibia	12	Failed
15	3+6	Male	Blount (Langenskoid 3)	Varus	Tibia	Tibia	36	Resolved, (right limb failed)
16	3 years	Female	Blount (Langenskoid 3)	Varus		Tibia	16	Resolved
17	2+10	Female	Blount (Langenskoid 3)	Varus		Tibia	16	Resolved
18	5 years	Female	Blount (Langenskoid 3)	Varus		Tibia	18	Resolved
19	3	Female	Blount (Langenskoid 3)	Varus		Tibia	16	Resolved
20	4+6	Female	Blount (Langenskoid 3)	Varus	Tibia	Tibia	12	Failed
21	4+10	Male	Blount (Langenskoid 3)	Varus		Tibia	22	Failed

IGV: Idiopathic genu valgus, MED: Multiple epiphyseal dysplasia

Case number	Deformity	MAD pre (mm)	MAD post (mm)	Improvement (mm)	Status
1	Valgus	R 15 L 10	R 15 L 10	R0 L 0	Failed
2	Valgus	L 82	L 82	0	Failed
3	Valgus	R 78 L25	R20+L30+	R 78 L 20	Resolved
4	Valgus	R 27 L 16	+5 L-5	R 27 L 11	Resolved
5	Valgus	R 40 L 40	R+5 L+5	R 45 L 45	Resolved
6	Valgus	R 39 L 37	R -2 L 0	R 37 L 37	Resolved
7	Valgus	R 24	R+5	R 29	Resolved
8	Varus	R 40 L 40	R 5 L 5	R 35 L 35	Resolved
9	Varus	R 70 L 63	R 25 L 25	R 45 L 38	Failed
10	Varus	R 48 L 48	R 5 L 5	R 43 L 43	Resolved
11	Varus	L37 R 35	L37 R 35	L0 R0	Failed
12	Varus	R 15 L 14	R5 L 2	R 10 L 12	Resolved
13	Varus	R 24 L 32	R 24 L 32	R 0 L 0	Failed
14	Varus	L 61	L 59	L2	Failed
15	Varus	L 38	L0	L38	Resolved
16	Varus	R 89 L 100	R50 L 0	R 39 L100	Resolved
17	Varus	L37	L20+ valgus	L57	Resolved
18	Varus	L 10	L+ 5valgus	L 15 mm	Resolved
19	Varus	L35	L+ 2 valgus	L37	Resolved
20	Varus	R 15 L 20	R42 L35	R0 L0 failed	Failed
21	Varus	L24	L45	L0/failed	Failed

# Table 2: Reflecting Mechanical axis deviation distance measurement pre and post-correction with the amount of improvement and outcome

MAD mean improvement is 2.5 mm/month in the valgus group compared to 2.35 mm/month in the varus group. MAD: Mechanical axis deviation, R: Right, L: Left

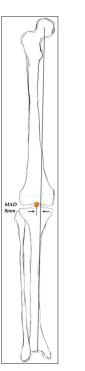

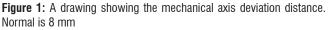

knee as described [Figure 3]; failed cases are those that did not achieve that or failed to show good progression during an expected time frame (12–24 months) or needed an osteotomy as such.

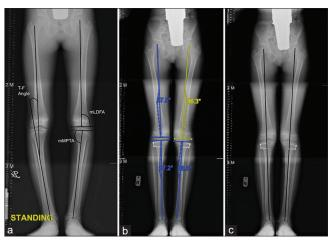

**Figure 2:** A 12-year-old girl case of bilateral adolescent tibia vara (a) mechanical lateral distal femoral angle, mechanical medial proximal tibial angle, tibio-femoral angle (b) 12 months postcorrection, note the screw divergence to about 40 degrees (c) normal mechanical axis within the inner two zones

Overall, there were 21 cases of which 13 resolved (22 segments), while 8 cases failed (11 segments) to achieve normalized mechanical axis. There were 11 females and 10 males; there were 13 bilateral and 8 unilateral cases. The mean age was 6.5 years (3–12.6 years) and weight ranged from 15 kg unto 91 kg.

The preoperative deformity ranged from  $65^{\circ}$  varus to  $45^{\circ}$  valgus, the mean deformity for genu varus was  $23.1^{\circ}$ , and

Case number	Pre mMPTA (°)	Post mMPTA (°)	Improvement (°)	Pre T-A angle (°)	Post T-A angle (°)	Improvement (°)
8	R 72 L 72	R 87 L 87	R 17 L 17	R 20 L 20	R 0 L 0	R 20 L 20
9	R 56 L 52	R 67 L 52	R 9 L 0	R 40 L 40	R 25 L 25	R 15 L 15
10	R72 L 72	R L 85 L 85	R 13 L 13	R20 L 20	R 6 L 6	R 26 L 26
11	R 77 L 80	R 77 L 80	R 0 L 0	R 15 L 20	R 15 R 20	R 0 L 0
12	R 79 L 79	R 90 L 90	R 11 L 11	R 12 L 12	R 6V L 6 V	R 18 L 18
13	R77 L 77	R 77 L 77	R0 L0	R 13 L14	R 13 L14	R0 L 0
14	L83	L 83	LO	L13	L13	L 0
15	L 76	L88	L12	L 25	L0	25
16	R 67 L 62	R 72 L 86	R 5 L 24	R 53 L65	R 25 L + 5V	R 32 L 70
17	R 67 L 66	R 67 L 66	R0 L0	R25 L24	R 22 L 20	R3 L 4
18	L 75	L85	L10	L 20	L+15	35
19	L 83	L89	L6	L20	L10+	30
20	L72	L87	L15	L18	+2 valgus	20
21	L69	L69	LO	L30	L40 varus	0

Table 3: Patients with genu varus, measuring mechanical medial proximal tibia angle, T-F angle, and the correction achieved

Mean of correction in tibia was 0.58 degrees/month, mean of T-F angle correction is 1.3 degrees/month. mMPTA: Mechanical medial proximal tibia angle, R: Right, L: Left

Table 4: Patients with genu valgus, m	asuring mechanical lateral distal f	emoral angle, T-F angle, and the correction
achieved		

Case number	mLDFA (°)	mLDFA (°)	Improvement in (°)	Pre T-F angle (°)	Post T-F angle (°)	Improvement (°)
1	R 77 L 77	R 80 L 80	R 3 L 3	R 25 L 25	R 20 L 20	R 5 L 5
2	L57	L57	0	35	35	0
3	R64 L80	R88 L88	R22 L8	R 45 L 15	R 6v L6 v	R 51 L 21
4	R 70 L 70	R 80 L 80	R 10 L 10	R 30 L 16	R 0 L 0	R 30 L 16
5	R 78 L78	R 86 L86	R 8 L 8	R 25 L 25	R 6 L 6	R 19 L 19
6	R72 L76	R 87 L 87	R 15 L 15	R 23 L 23	R 6 L 6	R 17 L 17
7	R 86	R86	R 0	R 18	R 5V	R 23

Mean of correction of mLDFA was 0.69 degrees/month, mean of corection of T-F angle was 1.7 degrees/month. mLDFA: Mechanical lateral distal femoral angle, R: Right, L: Left

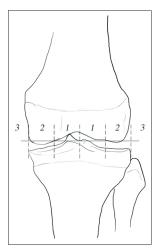

**Figure 3:** A drawing illustrates the six zones of the knee. Surgical indication is deemed necessary when the mechanical axis fall outside the inner two zones. As this has been reflected in affecting the ground reaction forces

the mean deformity for genu valgus was 28.7°. The MAD distance<sup>[13]</sup> was recorded [Figure 1], which is a good reflection of correction as well as the effect it has on hip and ankle biomechanics.<sup>[14]</sup> The MAD ranged from 100 mm varus to

75 mm valgus. The preoperative mLDFA ranged from  $57^{\circ}$  to  $86^{\circ}$ , and the mMPTA ranged between  $56^{\circ}$  and  $83^{\circ}$ .

The mean duration of implantation was 13.6 months in the range of 12–24 months. This is probably reflected back to the wide range and diversity of the deformities and the wide scope of underlying pathology. There was a mean rate of correction of  $0.69^{\circ}$  ( $0.25^{\circ}-1.8^{\circ}$ )/month in the distal femur and  $0.58^{\circ}$  ( $0.4^{\circ}-1.4^{\circ}$ )/month in the proximal tibia. The mean improvement of the MAD in the varus cases was 2.35 mm/month and in the valgus group was 2.5 mm/month. During the implantation period, the mean rate of correction of T-F angle was  $1.5^{\circ}$ /month.

Overall, all patients maintained adequate sagittal balance and the adequate horizontal plane of the axis during the implantation period. No element of leg length discrepancy was noted or iatrogenic premature physeal arrest. All wounds healed nicely without either superficial or deep infection noted. Furthermore, all patients were fully ambulant and pain-free, usually within 1–2 weeks after surgery.

Follow-up was planned at 3, 6, and another 6 months, depending on how fast the deformity was improving.

## DISCUSSION

In this study, all cases of genu valgus resolved with good correction. One patient had a rebound phenomenon (2 femurs) after 2 years from implant removal. A case of traumatic genu valgus was resistant, requiring a distal femur corrective osteotomy at a later age. Our series revealed satisfactory outcomes in cases of infantile Blount's (Langenskiold II-III).<sup>[15]</sup> The rate of correction was much influenced by the physis treated and the child's age and more or less to the weight of the patient in certain cases, such as infantile or adolescent Blount's.[16] Out of the seven cases, five completely resolved and two cases failed. The failed cases were quite obvious that were related to high body mass index (BMI) (about 43 kg/m<sup>2</sup>).<sup>[16]</sup> Furthermore, the presence of lateral thrust during gait implying a lax lateral collateral ligament. It was generally observed that the time to the correction of the neutral mechanical axis was longer. One case of Blount's disease required three consequent repetitive surgeries to normalize the mechanical axis. Cases of Vitamin D deficiency were four cases: two of them resolved and two failed. Those failed recalcitrant cases were Vitamin D-dependent rickets Type 1 and Vitamin D-resistant rickets with extensive deformity and poor bone quality.

With regard to adolescent tibia vara [Figure 2], the correction was very limited, and only one of the four cases resolved. Many authors have explained failures as a result of the age of the patient and the fact that there was not enough growth potential left for guided growth. Chronological age is a controversial parameter, as is bone age, which is based on the Greulich and Pyle Radiographic Atlas of Skeletal Development. However, most of them had an open physis, and it was cross-checked with hands bone age.

From a complication perspective, an event of a broken screw (4.5 mm) was encountered in a case of infantile Blount's; the patient had a BMI of 43 kg/m<sup>2</sup>. Another case scenario was screw migration in a patient with Vitamin D-resistant rickets. It could be due to the surgical technique as the result of the distal screw was not well engaged in the epiphysis and was quite close to the growth plate; during follow-up, the whole system was found to be migrated to the metaphysis. Such a scenario was also reported in a study by Ballal *et al.*<sup>[12]</sup>

We have noted that in our Blount's cases, the Langenskiold stage,<sup>[15]</sup> BMI, and the presence of the lateral thrust decreased the efficacy of the TBP; moreover, the duration was longer. One of the patients needed three surgeries of TBP exchanges as it reached the maximum limit, and the patient was still having sufficient potential for growth.

Schroerlucke *et al.* showed a high rate of implant failure with TBP in the series with 18 Blount's disease patients, with eight hardware failures, mostly postulated due to high BMI. In our study, we had seven Blount's cases, of which two cases failed to correct; it was directly proportional to the very high BMI and presence of the lateral thrust, which concurs Schroerlucke *et al.*'s observations.<sup>[16]</sup>

We cannot completely conclude that TBP should not be used in "sick physis." This term reflects sickness because of gravity, eccentric loading, and ligament laxity, compounded by associated shear and torsional forces.<sup>[9,17]</sup> However, parents should be informed about the risks of needing multiple surgeries, failures, and longer durations to attain correction. Cases of nutritional rickets correct dramatically, but recalcitrant cases probably reflect the intense metabolic background, such as in our cases, Vitamin D-dependent and -resistant rickets.

In our study, we had observed limited use of TBP with adolescent tibia vara. McIntosh *et al.*<sup>[18]</sup> concluded in their study that lateral hemiepiphysiodesis for the treatment of adolescent tibia vara should be reserved for younger patients <14 years with mild preoperative varus deformity and BMI <45 kg/m<sup>2</sup>.

Generally, genu valgum had a better and faster correction than genu varus, which was evident in our study. The causes of this need to be further addressed; speculations such that the femur has more contribution to the overall general limb length has been put forward.<sup>[19]</sup> In addition to this, we had two cases of genu valgum with an underlying multiple epiphyseal dysplasia, who had excellent outcomes.

The limitations of this study are reflected in the small number of patients and its retrospective design.

# CONCLUSION

Hemiepiphysiodesis with TBP still stands to be a valid procedure for coronal plane deformities correction around the knee. Adequate patient selection is needed for better outcome. This implies noting the pathological background , "healthy physis" being faster to correct than "sick physis". Patients with more than 3 years of growth potential before maturity had better and faster outcomes. The severity of the deformity affected the rate of correction, which is further influenced by physis treated, femurs faster than tibias and hence a general observation that valgus deformities tend to correct faster than varus deformities.

#### Recommendations

Future studies are needed to assess TBP in correcting frontal plane deformities, such as flexion contractures. The presence of new designs in the market such as hinged plates needs to be compared to TBP, to check for and significant differences in treating such deformities in general.

#### **Ethical approval**

IRB approval granted from King Fahad Medical City, Riyadh, Saudi Arabia, Ethical Committee IRB Log No. 20-231E.

#### **Declaration of patient consent**

The authors certify that they have obtained all appropriate patient consent forms. In the form the patient(s) has/have given his/her/their consent for his/her/their images and other clinical information to be reported in the journal. The patients understand that their names and initials will not be published and due efforts will be made to conceal their identity, but anonymity cannot be guaranteed.

#### Acknowledgment

The authors would like to thank Dr. Rana AL-Rasheed for helping with the drawings.

#### **Financial support and sponsorship**

This research did not receive any specific grant from funding agencies in the public, commercial, or not-for-profit sectors.

#### **Conflicts of interest**

There are no conflicts of interest.

#### **Authors' contribution**

MIAG and AAA conceived and designed the study, conducted research, provided research materials, and collected and organized data. MA and AK analyzed and interpreted data. MIAG and KK wrote the initial and final draft of the article and provided logistic support. All authors have critically reviewed and approved the final draft and are responsible for the content and similarity index of the manuscript.

## References

- 1. Boero S, Michelis MB, Riganti S. Use of the eight-Plate for angular correction of knee deformities due to idiopathic and pathologic physis: Initiating treatment according to etiology. J Child Orthop 2011;5:209-16.
- Phemister DB. Operative arrestment of longitudinal of bones in the treatment of deformities. J bone Joint Surg Am 1933;15:1-15.
- Scott AC, Urquhart BA, Cain TE. Percutaneous vs. modified phemister epiphysiodesis of the lower extremity. Orthopedics 1996;19:857-61.
- Bowen JR, Johnson WJ. Percutaneous epiphysiodesis. Clin Orthop Relat Res 1984;190:170-3.
- Blount WP, Clarke GR. Control of bone growth by epiphyseal stapling; a preliminary report. J Bone Joint Surg Am 1949;31A:464-78.
- 6. Mielke CH, Stevens PM. Hemiepiphyseal stapling for knee deformities

in children younger than 10 years: A preliminary report. J Pediatr Orthop 1996;16:423-9.

- Métaizeau JP, Wong-Chung J, Bertrand H, Pasquier P. Percutaneous epiphysiodesis using transphyseal screws (PETS). J Pediatr Orthop 1998;18:363-9.
- Khoury JG, Traverse JO, Mconnell S, Zeiders G, Sanders JO. Results of screw epiphysiodesis for the treatment limb length discrepancy and angular deformities. J Pediatr Orthop 2007;27:623-8.
- 9. Stevens PM. Guided growth for angular correction: A preliminary series using a tension band plate. J Pediatr Orthop 2007;27:253-9.
- Burghardt RD, Herzenberg JE, Standard SC, Paley D. Temporary hemiepiphyseal arrest using a screw and plate device to treat knee and ankle deformities in children: A preliminary report. J Child Orthop 2008;2:187-97.
- Burghardt RD, Herzenberg JE. Temporary hemiepiphysiodesis with the eight-Plate for angular deformities: Mid-term results. J Orthop Sci 2010;15:699-704.
- Ballal MS, Bruce CE, Nayagam S. Correcting genu varum and genu valgum in children by guided growth: Temporary hemiepiphysiodesis using tension band plates. J Bone Joint Surg Br 2010;92:273-6.
- 13. Paley D. Principles of Deformity Correction. Berlin: Springer; 2002.
- Fraser RK, Dickens DR, Cole WG. Medial physeal stapling for primary and secondary genu valgum in late childhood and adolescence. J Bone Joint Surg Br 1995;77:733-5.
- Langenskiold A. Tibia vara; (osteochondrosis deformans tibiae); a survey of 23 cases. Acta Chir Scand 1952;103:1-22.
- Schroerlucke S, Bertrand S, Clapp J, Bundy J, Gregg FO. Failure of Orthofix eight-Plate for the treatment of Blount disease. J Pediatr Orthop 2009;29:57-60.
- Stevens PM, Klatt JB. Guided growth for pathological physes: Radiographic improvement during realignment. J Pediatr Orthop 2008;28:632-9.
- McIntosh AL, Hanson CM, Rathjen KE. Treatment of adolescent tibia vara with hemiepiphysiodesis: Risk factors for failure. J Bone Joint Surg Am 2009;91:2873-9.
- Danino B, Rödl R, Herzenberg JE, Shabtai L, Grill F, Narayanan U, et al. Guided growth: Preliminary results of a multinational study of 967 physes in 537 patients. J Child Orthop 2018;12:91-6.