

# Journal of Musculoskeletal Surgery and Research

Article in Press

Original Article

# Surgical treatment of flexible flatfoot in adolescents: Sinotarsic endorthesis

Valentina Manuri, MD.<sup>1</sup>, Salvatore Moscadini, MD.<sup>1</sup>, Luca Salmeri, MD.<sup>1</sup>, Angelo Miceli, MD.<sup>1</sup>, Lawrence Camarda, MD.<sup>1</sup>, Ludovico Lucenti, MD.1

Department of Precision Medicine in Medical, Surgical and Critical Care (Me.Pre.C.C.), University of Palermo, Palermo, Italy.

### \*Corresponding author:

Ludovico Lucenti, Department of Precision Medicine in Medical, Surgical and Critical Care (Me.Pre.C.C.), University of Palermo, Palermo, Italy.

ludovico.lucenti@gmail.com

Received: 22 June 2024 Accepted: 06 September 2024 Epub ahead of print: 11 December 2024

# DOI

10.25259/JMSR\_217\_2024

Quick Response Code:



# **ABSTRACT**

Objectives: The surgical procedure of arthroereisis for flexible flatfoot involves placing a screw or spacer between the talus and calcaneus, limiting the excessive inclination of the calcaneus. This study aimed to evaluate the clinical results of patients treated using an endosenotarsal screw.

Methods: Seventy-three patients were treated with arthroereisis (54 unilateral and 19 bilateral) using the Fit-As subtalar screw (Gemes®). A total of 92 screws were implanted. Pre- and post-operative clinical evaluations were performed before and 3 months after the operation.

Results: The median follow-up period was 46 months (12-80 months). The average age at the time of surgery was 12 years (range 8-19 years). The mean pre-operative American Orthopedic Foot and Ankle Society (AOFAS) score was 63.7/100, while the mean post-operative AOFAS score was 98.6/100. The average pre-operative disability index Foot and Ankle Disability Index Questionnaire was 77.7/104, whereas the average post-operative index was 102.3/104. None of the treated patients required surgical screw removal at the time of the final follow-up.

Conclusion: The results obtained in this series of patients with Fit-As titanium endorthesis are in accord with those reported in the literature and lead to good clinical results, the absence of complications, and the unnecessary removal of the device.

Keywords: Adolescents, Arthroereisis, Calcaneo-stop, Endorthesis, Flatfoot, Pes planovalgus

# INTRODUCTION

Flexible flatfoot (also known as pes planovalgus) is a morphologic modification of the foot characterized by a reduction in the plantar arch, sometimes related to hindfoot valgus. [1,2]

In a flatfoot, detorsion of the plantar helix along the longitudinal hinge, constituted by the functional articulation between the talus and calcaneus, is detected, leading to altered foot anatomy. This condition is clinically characterized by:

- Heel valgus with pronation of the cuboid;
- Inferomedial descent of the talar head, which is associated with synchronous displacement of the navicular and the three medial rays. [3,4]

How to cite this article: Manuri V, Moscadini S, Salmeri L, Miceli A, Camarda L, Lucenti L. Surgical treatment of flexible flatfoot in adolescents: Sinotarsic endorthesis. J Musculoskelet Surg Res. doi: 10.25259/JMSR\_217\_2024



This is an open-access article distributed under the terms of the Creative Commons Attribution-Non Commercial-Share Alike 4.0 License, which allows others to remix, transform, and build upon the work non-commercially, as long as the author is credited and the new creations are licensed under the identical terms. @2024 Published by Scientific Scholar on behalf of Journal of Musculoskeletal Surgery and Research

The plantar vault is formed through a re-alignment process of the talocalcaneal joint. The foot has a physiological valgus of the hindfoot that can reach 12-15° from birth to 12 months. This valgus angle stabilizes to around 5-7° by the 5th year, eventually reaching a "normal" valgus position of the hindfoot, which is <5° on completion of the maturation process. A flatfoot deformity can occur when this process is troubled due to intrinsic or extrinsic factors. [3,4]

In 95% of cases, a certain degree of flatness is considered physiological at the age of 3 years, often referred to as "loose foot." In these instances, there is a potential for spontaneous correction, with the foot progressing toward definitive maturation and regular support by the age of 6-8 years. This necessitates ongoing monitoring over time. Only 5% of cases will develop into idiopathic pathological flatfoot. [3,4]

The clinical classification divides flatfoot into rigid or flexible based on the mobility of the subtalar or other tarsal joints.<sup>[5,6]</sup> Furthermore, based on the relationship between the isthmus and the entire area of the foot at the podometric examination, this pathology can be divided into 3° [Figure 1]:

- 1sto: between 1/3 and 2/3
- 2<sup>ndo</sup>: between 2/3 and the entire width of the heel
- 3<sup>rdo</sup>: beyond the width of the heel.<sup>[7]</sup>

From a radiological point of view, Meary's angle is evaluated: the angle, that is, between the talus and the first metatarsal in the latero-lateral projection of the foot [Figure 2].

In the physiological foot, Meary's angle is a straight line between the talus and the first metatarsal, with a relative angle of 180°. On the other hand, in the pronated valgus foot, it forms two consecutive lines with a lower convex angle.<sup>[7]</sup>

Over the years, various surgical corrections have been proposed for the treatment of flexible flatfoot in adolescents.

1000 Ш

Figure 1: Degrees of flatfoot. N: Footprint is normal, I: Plantar arch reduced but still present, the width of the midpart of the foot is between 1/2 and 1/3 of the width of the anterior part, II: The width of the midpart of the foot is between 2/3 and the entire width of the heel, III: Plantar arch completely absent, the isthmus is beyond the width of the heel.

They include soft-tissue procedures (e.g., tendon transfers), re-alignment osteotomies, arthrodesis, and range of motion (ROM) non-limiting techniques without bone fusion (e.g., arthroereisis)[8] [Table 1].

Arthroereisis is a non-fusion technique designed to limit the ROM without completely abolishing it. First introduced in the mid-1900s, this procedure involves the implantation of a metal, plastic, or bioabsorbable device within the sinus tarsi (endosenotarsal) or between the talus and calcaneus (extrasenotarsal). This device restricts excessive eversion of the subtalar joint, thereby preventing the collapse of the foot arch. The procedure is less invasive as it does not require osteotomies.<sup>[9,10]</sup>

Complications such as malpositioning of the implant, improper corrections, loosening of the implant, intolerance to fixation devices, fibular spasms, and persistent pain have been reported. These complications can be treated by removing the endorthesis. More serious complications include fractures of the talar neck and the development of a subtalar fusion. However, many documented cases of osteoarthritis show favorable radiographic findings and improved foot alignment.[8]

Furthermore, when it is chronic or not treated, it can result in unwanted long-term sequelae affecting the entire lower limb.<sup>[5]</sup> The early approach to flatfeet implicates conservative procedures, such as rest, anti-inflammatories, physical therapy, and orthotics; surgical intervention is reserved for children who have symptoms and are either over 8 years of age or do not respond to conservative treatment.[11]

Various surgical corrections have been suggested, often depending on the geographical area of reference. In Western and Southern Europe, the arthroereisis procedure is more widespread. The operating process involves placing a screw or spacer between the talus and calcaneus, restricting the extreme inclination of the calcaneus. [12] The surgical wound

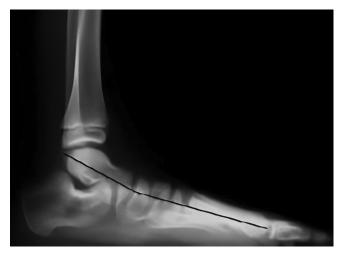

Figure 2: Meary's angle.

is very short, and functional recovery is rapid. The present study aimed to evaluate the clinical results of consecutive patients treated for flatfoot with arthroeresis using an exosinotarsal device.

# MATERIALS AND METHODS

All patients were affected by idiopathic flexible and symptomatic pronated valgus flatfeet with or without associated foot or lower limb deformities such as juvenile hallux valgus, short Achilles tendon, and knee valgus. [13]

Inclusion criteria were as follows: Skeletal immaturity with growth cartilage visible on pre-operative foot radiographs; flexible flatfoot deformity; and symptoms (pain, reduced function, and/ or limitations) not responsive to conservative treatment.

The exclusion criteria were as follows: Body mass index (BMI) >30, age <8 years and over 20 years, and association with other rigid deformities such as tarsal synostosis, arthritic pathologies, joint stiffness, and neurological pathologies characterized by ligament laxity, congenital or post-traumatic flatfoot, diabetes, or immunological diseases. The primary demographic and clinical data were recorded, including sex, underlying pathologies, age at surgery, operated side, BMI, type of surgery, any concomitant procedures carried out, and the duration of follow-up [Table 2].

Pre- and post-operative clinical evaluations were performed before the operation. Three months after surgery, using the American Orthopedic Foot and Ankle Society's (AOFAS) Scale for ankle and hindfoot (Italian version validated by the Italian Foot Surgery Society),[14] and the Foot and Ankle Disability Index (FADI) Questionnaire [Figures 3 and 4].[15] The AOFAS scale for ankle and hindfoot score comprises nine items organized into three categories: Pain (40 points), functional aspect (50 points), and alignment (10 points), summing up to a total of 100 points.[14] Patients responded to items related to pain and functional limitation, while an examiner evaluated the alignment items. The FADI is a selfreport tool designed to assess the function. It encompasses 34 items categorized into two subscales. The first subscale comprises 26 items addressing activities of daily living (ADL) and pain, while the second subscale includes eight items focusing on sports activities. Each item is evaluated using a five-point Likert scale (4-0). Subsequently, the scores are transformed into percentages. Scores for the ADL and sports subscales are calculated independently.[15]

# Surgical technique

One surgeon, trained in foot and ankle surgery, performed all the surgeries. Under antibiotic prophylaxis, all patients were treated with local anesthesia using 5 mL of lidocaine hydrochloride 20 mg/mL associated with intravenous sedation and analgesia. Patients were placed in a supine position on the operating table without a hemostatic tourniquet. A 1 cm skin incision was made at the level of the sinus tarsi. A guide wire was inserted between the talus and the calcaneus, and on this, a trial endorthesis was placed until good alignment was clinically observed. At this point, the definitive screw was inserted [Figure 5]. Post-operatively, immediate full-weight bearing was allowed. If Achilles tendon lengthening and tibialis posterior re-tensioning were performed, non-weight bearing was suggested, and a cast was maintained for 3 weeks.

Table 1: Surgical treatment options for the management of pediatric flexible flatfoot.

| U                      | 1 0   | 1  |   |
|------------------------|---|--|---|
| Procedure              | Description   | Pros   | Cons  |
| Soft tissue procedures | Achilles lengthening to improve ankle range of motion Tendon transfers to realign muscular forces across the foot | May be used as adjunct with other procedures   | Less efficacy when performed in isolation                       |
| Osteotomy              | Cutting and realigning bones to correct pathologic alignment  | A powerful surgery that offers large corrective capabilities                             | Relies on bone healing to maintain correction                   |
|                        |   | Reliable outcomes when performed correctly   | Possibility of overcorrection                                   |
| Arthrodesis            | Fusion of joint to reduce motion and maintain joint alignment   | Provides definitive correction   | Irreversible elimination of joint movement                      |
|                        | , .   | Very powerful correction   | Degeneration of adjacent joints                                 |
|                        |   |  | Only used as last resort for children with physiologic flatfoot |
| Arthroereisis          | Insertion of metal, silicone, or biodegradable implant into talocalcaneal joint                                   | Minimally invasive implant<br>may be removed<br>Does not alter bony or muscle<br>anatomy | True long-term corrective ability unknown                       |

| Table 2: Main parameters. |              |                        |  |  |
|---------------------------|--------------|------------------------|--|--|
| Patients                  | 73 Patients  | 54 unilateral implants |  |  |
| O.                        | 92 Implants  | 19 bilateral implants  |  |  |
| Sex                       |              | 29 females             |  |  |
|                           |              | 44 males               |  |  |
| Average Age               | 12 years old | 8 years old min.       |  |  |
|                           |              | 19 years old max.      |  |  |
| Follow-up                 | 46 months    | 12 months min.         |  |  |
|                           |              | 80 months max.         |  |  |

#### Radiographic assessment

All patients underwent a pre-operative radiographic evaluation with Meary's angle assessment. Meary's angle is determined by the relationship between a line traced along the longitudinal axes of the talus (mid-talar axis) and the first metatarsal (first metatarsal axis). This angle, also known as the talus-first metatarsal angle, is employed in assessing the severity of pes planus through lateral weight-bearing foot radiographs.<sup>[7]</sup>

# **RESULTS**

Between November 2015 and September 2022, 512 consecutive patients underwent surgery for flatfoot. Of these, 73 patients were treated with arthroereisis (54 unilateral and 19 bilateral) using the Fit-As subtalar screw (Gemes®) [Figure 6]. Twentynine females and 44 males were treated surgically. A total of 92 screws were implanted in these patients.

The main follow-up period was 46 months (12-80 months). The average age at the time of surgery was 12 years (range 8-19 years). No complications were observed, such as dehiscence of the surgical wound, early intolerance of the fixation implant, displacement of the fixation implant, or infections. Other complications, such as pain in the surgical scar, local symptoms at the incision, screw loosening, and contracture of peroneal muscles, were not reported.

A statistical improvement was noted when comparing pre- and post-operative scores. Specifically, the mean preoperative AOFAS score was 63.7/100, while the mean post-operative AOFAS score was 98.6/100. The average pre-operative disability index (FADI Questionnaire) was 77.7/104, whereas the average post-operative index was 102.3/104 [Figure 7]. None of the treated patients required surgical screw removal at the time of the final follow-up.

# **DISCUSSION**

The flatfoot is a morphological alteration of the foot characterized by a decrease in the plantar arch, associated or not with the presence of hindfoot valgus.<sup>[1,2]</sup> There are numerous evidence in the literature in favor of correcting flexible flatfoot with the use of absorbable and nonabsorbable subtalar endorthesis.<sup>[16]</sup> In the studies by Giannini et al., [9,17] as early as 1 year after the intervention, recovery of joint excursion, foot stability in monopodial stance, rapid clinical and radiographic improvement, a significant reduction in the pronator moment of the tibiotarsus foot complex during walking, and earlier normalization of load absorption and propulsion abilities were observed. This technique, according to other authors, [3,4,12,18] is easy to perform, less traumatic, and has a short hospitalization time, warranting easily manageable post-operative pain and sparing of endosinotarsal proprioceptive structures, as the joint is not damaged.

However, the chance of further removal of the screw must be considered once the correction has taken place and stabilized or in the event of intolerance to the fixation devices. In many cases, the decision is made to carry out the operation in a bilateral and contemporary way. In the experience conducted by Moscadini et al.,[19] it was observed that this led to symmetrical neuromotor re-coordination and reduction of psychophysical traumas due to deferred operations.

The experience we reported in the treatment of flexible flatfoot with endorthesis is largely positive, considering the excellent results obtained on the evaluation scales: The resulting average value of the post-operative AOFAS score was 98.62/100, compared to a pre-operative value of 63.73/100. The average disability index given by the FADI questionnaire went from 77.76/104 to 102.30/104.

The main limitations of the scales are the non-specificity and high subjectivity of the pathology in question. In addition, post-operative radiographic controls demonstrate a normalization of Meary's angle.

As reported in other studies, [3,12] compared to other surgical techniques for treating flatfoot, this technique offers several advantages. The brief surgical duration (approximately 10 min per foot) minimizes the risk of infection and anesthesia-related complications. Conducting the procedure under assisted local anesthesia facilitates rapid post-operative recovery and significantly reduces the likelihood of adverse effects associated with anesthesia. It also allows the patient to be discharged on the same day. The simple surgical technique, minimally invasive concerning the anatomical structures without altering the foot's morphology, allows easy reproducibility and a rapid learning curve.

In our experience, the use of intraoperative fluoroscopy has been retained only for the first cases as it is not necessary once the technique has been mastered, thus avoiding exposure to ionized radiation for adolescent patients [Figure 8]. The operation can also be performed bilaterally in the same operating session and with the same anesthetic indications.

#### **AOFAS Ankle--Hindfoot Scale** Patient Name: \_\_\_\_\_ Patient MRN: Date: I. Pain (40 points) Sagittal motion (flexion plus extension) +40 None Normal or mild restriction (30° or +8 Mild, occasional +30 more) Moderate, daily +20 Moderate restriction (15° --- 29°) +4 Severe, almost always present +0 Severe restriction (less than 15°) +0 II. Function (50 points) Hindfoot motion (inversion plus eversion) Activity limitations, support requirements Normal or mild restriction (75% ---+6 No limitations, no support +10 100% normal) No limitation of daily activities. Moderate restriction (25% --- 74%) +3 limitations of recreational activities. +7 normal) no support Marked restriction (less than 25% of +0 Limited daily and recreational +4 activities, cane Severe limitation of daily and Ankle-hindfoot stability (anteroposterior, recreational activities, walker, +0 varus-valgus) crutches, wheelchair, brace Stable +8 Definitely unstable +0 Maximum walking distance, blocks Greater than six +5 III. Alignment (10 points) Four-six +4 Good, plantigrade foot, ankle-hindfoot +10 One-three +2 well aligned Less than one +0 Fair, plantigrade foot, some degree of ankle-hindfoot malalignment +5 Walking surfaces observed, no symptoms No difficulty on any surface +5 Poor, nonplantigrade foot, severe +0 Some difficulty on uneven terrain, malalignment, symptoms +3 stairs, inclines, ladders Severe difficulty on uneven terrain, IV. Total Score (100 points): +0 stairs, inclines, ladders Pain Points + Function Points + Gait abnormality \_\_\_ Alignment Points = None, slight +8 Obvious +4 Marked +0 \_\_\_\_\_ Total Points/100 points

Figure 3: American orthopedic foot and ankle society (AOFAS) score.

Compared to other techniques, this results in short healing times, early concession of the load, absence of plaster immobilizations, unless concurrent ancillary procedures were performed as well on the soft tissues, early resumption of normal daily and social activities, rapid hospitalization, and considerable reduction of health costs.

Biologically inert titanium synthetic devices guarantee the absence of reactive inflammation in the post-operative follow-up, immediate talocalcaneal alignment, and block of calcaneal valgus under load without affecting joint functionality, characterized by better tolerability even compared to absorbable materials.[16,20]

Pain reduction occurs quickly with the possibility of immediate loading, allowing rapid adaptation to the new proprioceptive and nociceptive structure with little recourse to common analgesics.

# The Foot and Ankle Disability Index (FADI) Score and Sports Module

| Patient Name:   | Date:  |  |  |  |
|---|--|--|--|--|
| , ,   | nat most closely describes your condition within the past week by activity in question is limited by something other than your foot or |  |  |  |
| 0 Unable to do 2 Moderate of 1 Extreme difficulty 3 Slight difficu  |  |  |  |  |
| Standing  | Walking up hills   |  |  |  |
| Walking on even ground  | Walking down hills   |  |  |  |
| Walking on even ground without shoes  | Going up stairs  |  |  |  |
| Walking on uneven ground  | Going down stairs  |  |  |  |
| Stepping up and down curves   | Squatting  |  |  |  |
| Sleeping  | Coming up to your toes   |  |  |  |
| Walking initially   | Walking 5 minutes or less  |  |  |  |
| Walking approximately 10 minutes  | Walking 15 minutes or greater  |  |  |  |
| Home responsibilities   | Activities of Daily Living   |  |  |  |
| Personal Care   | Light to moderate work (standing, walking)   |  |  |  |
| Heavy work (push/pulling, climbing, carrying)   | Recreational activities  |  |  |  |
| Sports Module:  |  |  |  |  |
| Running   | Jumping  |  |  |  |
| Landing   | Squatting and stopping quickly   |  |  |  |
| Cutting, lateral movements  | Low-impact activities  |  |  |  |
| Ability to perform activity with your normal technique  | Ability to participate in your desired sports as long as you would like  |  |  |  |
| Pain related to the foot and ankle:  Unbearable 2 Moderate F Severe Pain 3 Mild Pain  | Pain 4 No Pain   |  |  |  |
| General level of pain   | Pain at rest   |  |  |  |
| Pain during your normal activity  | Pain first thing in the morning  |  |  |  |
| Office Use Only: Score:/136 points (FADI 104 points & SPORTS 32 points; No Disability 136)  Number of PT Sessions: Gender: M F Age:  ICD-9 Code: PT Initials: |  |  |  |  |

Figure 4: Foot and ankle disability index (FADI) questionnaire.

The results obtained in this series of patients with Fit-As titanium endorthesis align with those reported in the literature. They are characterized by the absence of complications and the unnecessary removal of the device.[12]

This study has some limitations. First, it included 73 patients, which is a limited sample size. It was conducted at a single institution and by a single surgeon, which may limit the applicability of the findings to other contexts. A larger cohort and a multicenter study would provide more robust data. The

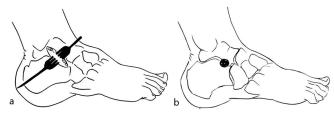

Figure 5: (a) Surgical technique. Approximately 2 cm incision centered on the sinus tarsi in the line passing between the fibular malleolus and the cuboid, (b) A lateral view of the screw inserted in the sinus tarsi.

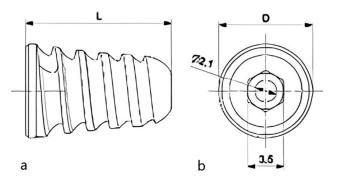

**Figure 6:** The screw used for arthroereisis procedure: (a) View of the screw at its maximum length, (b) View of the screw and its diameter.

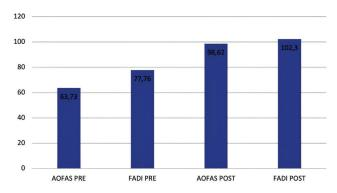

Figure 7: Results of the scores. AOFAS: American orthopedic foot and ankle society, FADI: Foot and ankle disability index.

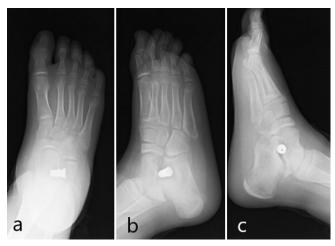

Figure 8: Post-operative radiographs: (a) AP view, (b) Oblique view, (c) Lateral view.

study is retrospective, and the absence of a control group, such as patients treated conservatively or with other surgical procedures, limits the study's results. The follow-up period ranged from 12 to 80 months, with a median of 46 months. It provides a good medium-term perspective, but longer follow-up and potential late-onset complications of the procedure were not investigated.

#### CONCLUSION

The use of Fit-As titanium endorthesis seems to be effective and safe for the treatment of flexible flatfoot in adolescents, with significant improvements in clinical outcomes, low risk of complications, and the advantages of a minimally invasive approach.

# RECOMMENDATIONS

To validate this study's findings, multicenter studies with larger sample sizes, an extended follow-up period, and a comparison with other conservative or surgical techniques are necessary.

# **AUTHORS' CONTRIBUTIONS**

Conceptualization, LC, VM, and SM; methodology, LC, VM, and LL; formal analysis, AM, LS; investigation, SM, AM; resources, VM; data curation, AM and VM; writing - original draft preparation, VM, LL and LC; writing review and editing, LL, VM, LS, and LC; visualization, and SM; supervision, LC. All authors have critically reviewed and approved the final draft and are responsible for the manuscript's content and similarity index.

# ETHICAL APPROVAL

This study protocol was reviewed and approved by the Ethical Committee of the University Teaching Hospital of Palermo. (No. 1017 - 19.07.2023).

# **DECLARATION OF PATIENT CONSENT**

Informed consent was waived per institutional protocol.

# USE OF ARTIFICIAL INTELLIGENCE (AI)-ASSISTED TECHNOLOGY FOR MANUSCRIPT **PREPARATION**

The authors confirm that there was no use of artificial intelligence (AI)-assisted technology for assisting in the writing or editing of the manuscript and no images were manipulated using AI.

# **CONFLICTS OF INTEREST**

There are no conflicting relationships or activities.

# FINANCIAL SUPPORT AND SPONSORSHIP

This study did not receive any specific grant from funding agencies in the public, commercial, or not-for-profit sectors.

# **REFERENCES**

- Bouchard M, Mosca VS. Flatfoot deformity in children and adolescents: Surgical indications and management. J Am Acad Orthop Surg 2014;22:623-32.
- Ueki Y, Sakuma E, Wada I. Pathology and management of flexible flat foot in children. J Orthop Sci 2019;24:9-13.
- Pavone V, Vescio A, Andreacchio A, Memeo A, Gigante C, Lucenti L, et al. Results of the Italian pediatric orthopedics society juvenile flexible flatfoot survey: Diagnosis and treatment options. J Pediatr Orthop B 2022;31:e17-23.
- Pavone V, Testa G, Vescio A, Wirth T, Andreacchio A, Accadbled F, et al. Diagnosis and treatment of flexible flatfoot: Results of 2019 flexible flatfoot survey from the European Paediatric Orthopedic Society. J Pediatr Orthop B 2021;30:450-7.
- Turner C, Gardiner MD, Midgley A, Stefanis A. A guide to the management of paediatric pes planus. Aust J Gen Pract 2020;49:245-9.
- Rome K, Ashford RL, Evans A. Non-surgical interventions for paediatric pes planus. Cochrane Database Syst Rev 2010;7:CD006311.
- Sheikh Taha AM, Feldman DS, Painful flexible flatfoot, Foot Ankle Clin 2015;20:693-704.
- Carr JB 2<sup>nd</sup>, Yang S, Lather LA. Pediatric pes planus: A state-ofthe-art review. Pediatrics 2016;137:e20151230.
- Giannini BS, Ceccarelli F, Benedetti MG, Catani F, Faldini C. Surgical treatment of flexible flatfoot in children a four-year follow-up study. J Bone Joint Surg Am 2001;83-A:73-9.
- 10. Scharer BM, Black BE, Sockrider N. Treatment of painful pediatric flatfoot with maxwell-brancheau subtalar arthroereisis implant a retrospective radiographic review. Foot Ankle Spec 2010;3:67-72.
- 11. Dare DM, Dodwell ER. Pediatric flatfoot: Cause, epidemiology, assessment, and treatment. Curr Opin Pediatr 2014;26:93-100.

- 12. Pavone V, Costarella L, Testa G, Conte G, Riccioli M, Sessa G. Calcaneo-stop procedure in the treatment of the juvenile symptomatic flatfoot. J Foot Ankle Surg 2013;52:444-7.
- 13. Moscadini S, Moscadini G. Hallux valgus correction in young patients with minimally invasive technique. In: Waddell JP, editor. The role of osteotomy in the correction of congenital and acquired disorders of the skeleton. London: IntechOpen; 2012. Available from: https://www.intechopen.com/books/ the-role-of-osteotomy-in-the-correction-of-congenital-andacquired-disorders-of-the-skeleton/hallux-valgus-correctionin-young-patients-with-minimally-invasive-technique accessed on 2024 Jan 26].
- 14. Leigheb M, Janicka P, Andorno S, Marcuzzi A, Magnani C, Grassi F. Italian translation, cultural adaptation and validation of the "American Orthopaedic Foot and Ankle Society's (AOFAS) ankle-hindfoot scale". Acta Biomed 2016;87:38-45.
- 15. Leigheb M, Rava E, Vaiuso D, Samaila EM, Pogliacomi F, Bosetti M, et al. Translation, cross-cultural adaptation, reliability, and validation of the italian version of the Foot and Ankle Disability Index (FADI). Acta Biomed 2020;91:160-6.
- 16. Ruozi B, Belletti D, Manfredini G, Tonelli M, Sena P, Vandelli MA, et al. Biodegradable device applied in flatfoot surgery: Comparative studies between clinical and technological aspects of removed screws. Mater Sci Eng C Mater Biol Appl 2013;33:1773-82.
- 17. Giannini S, Girolami M, Ceccarelli F. The surgical treatment of infantile flat foot. A new expanding endo-orthotic implant. Ital J Orthop Traumatol 1985;11:315-22.
- 18. Nelson SC, Haycock DM, Little ER. Flexible flatfoot treatment with arthroereisis: Radiographic improvement and child health survey analysis. J Foot Ankle Surg 2004;43:144-55.
- 19. Moscadini G, Moscadini S, De Luca A. Calcaneo-stop surgery with conical talar screw for flat-valgus foot. Capsula Eburnea 2010;5:10-4.
- 20. Sena P, Manfredini G, Barbieri C, Mariani F, Tosi G, Ruozi B, et al. Application of poly-L-lactide screws in flat foot surgery: Histological and radiological aspects of bio-absorption of degradable devices. Histol Histopathol 2012;27:485-96.